MI

Medisight Imaging & Diagnostics

Digital X-ray · Ultrasound · CT · MRI

Prabhat Road, Lane 7, Erandwane, Pune 411004
Tel: +91 20 2567 3300
imaging@medisight.example

X-RAY CHEST PA VIEW

Patient Name	**: Mr. Rohit Verma**	Accession No.	: MI-XR-26-02148
Age / Sex	: 68 Y / Male	Modality	: Digital radiography (DR)
Patient ID	: GMS-10231	Study Date	: 14/02/2026
Referred By	: Dr. Ananya Rao	Reported	: 14/02/2026 01:30 PM

CLINICAL DETAILS

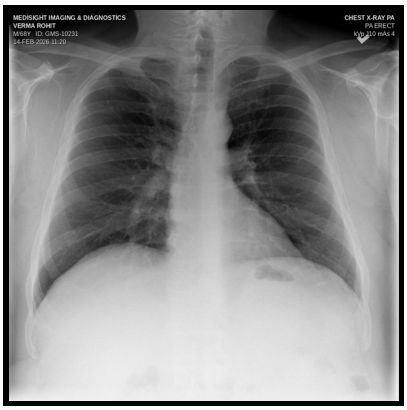
Cough for 2 weeks, non-smoker. Diabetic.

FINDINGS

Both lung fields are clear. No focal consolidation, mass or effusion. Cardiothoracic ratio within normal limits. Both costophrenic angles are clear. Hila normal. Bony thorax and soft tissues unremarkable.

IMPRESSION

1. **No active lung parenchymal lesion.**
2. **Normal cardiac size.**



Key image

Kindly correlate clinically. Not valid for medico-legal purposes.

Dr. Prasad Gokhale
MD (Radio-diagnosis), Consultant Radiologist